

Figure 1: Sagittal MRI of lumbar spine
(From Atlas of Human Anatomy, Jacobs S)

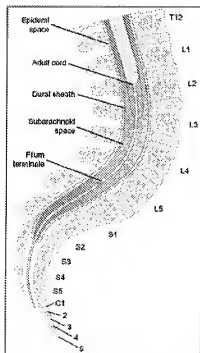

Figure 2: Sagittal diagram of lumbar spine
(From Atlas of Human Anatomy, Jacobs S)